

CASE REPORT

Appendiceal mucocele presenting as acute appendicitis; a case report

Yasar Khan¹, Muhammad Daud^{1*}, Waseem Ullah¹, Muhammad Faseeh¹, Aahan Attaullah¹,
Sahibzada Saad Ur Rehman¹ and Farhan Aslam¹

¹ Department of General Surgery, Lady Reading Hospital, Medical Teaching Institution, Peshawar, Pakistan.

ABSTRACT

Background: Appendiceal mucocele represents cystic expansion of the appendix caused by mucin accumulation, frequently mimicking acute appendicitis clinically.

Case Report: We present a case of elderly male who developed periumbilical discomfort, loss of appetite, and demonstrated positive rebound tenderness on examination. Imaging studies revealed an enlarged, perforated appendix which was initially interpreted as acute appendicitis. Intraoperatively, a significantly distended appendix measuring 4.0 x 2.5 cm containing thick, gelatinous mucoid contents was identified. Histological analysis established the diagnosis of appendiceal mucocele with mucin deposition and clear surgical margins. Postoperative recovery was uneventful. Complete surgical excision remains the primary treatment modality, with minimally invasive techniques being suitable for selected patients, although conventional open surgery was chosen in this instance due to perforation risk.

Conclusion: This case emphasizes the importance of preoperative radiological assessment, good surgical technique to prevent rupture with subsequent pseudomyxoma peritonei, and definitive histopathological diagnosis.

Keywords: Appendiceal Mucocele, Appendectomy, Mucinous Cyst Adenoma

This article may be cited as: Ullah W, Daud M. Appendiceal mucocele presenting as acute appendicitis: a Case Report. *Int J Pathol*; 23(3):197-202. <https://doi.org/10.59736/IJP.23.03.974>

Introduction

Appendiceal mucocele is a rare pathological condition characterized by abnormal accumulation of mucin within the appendiceal lumen, leading to its cystic dilation. This accounts for approximately 0.2-0.3% of appendectomies, with a higher incidence in individuals over 50 years and a slight female predominance (1, 2).

The descriptive term "mucocele" applies to simple retention cysts secondary to luminal obstruction (e.g., by fecoliths or fibrosis) to neoplastic in nature like mucinous cystadenoma or cystadenocarcinoma. Obstructive mechanisms lead to progressive distension which is responsible for complications such as perforation, intussusception, or pseudomyxoma peritonei (PMP), a feared consequence involving peritoneal dissemination of mucin producing cells (3). Clinically, appendiceal mucocele often manifests insidiously, with about 25-50% of cases discovered incidentally during imaging or surgery for unrelated conditions. Symptomatic presentations typically mimic acute appendicitis,

Corresponding author

Muhammad Daud

Department of General Surgery, Lady Reading Hospital, Medical Teaching Institution, Peshawar, Pakistan

Email: muhammadkmcite@gmail.com

including right lower quadrant pain, anorexia, nausea, or a palpable mass, as seen in majority of cases (4). Ultrasonography may reveal a hypoechoic cystic mass with the characteristic "onion skin" sign, indicative of layered mucin (5). Computed tomography (CT) is superior, demonstrating a low-attenuation, well-circumscribed mass arising from the appendix, often with curvilinear calcifications in 50% of cases (6). Magnetic resonance imaging (MRI) aids in differentiating mucin content through hyper intense T2 signals. Colonoscopy can identify the "volcano sign," a bulging appendiceal orifice with central dimpling. Elevated tumor markers like CEA and CA19-9 may suggest neoplastic etiology but lack specificity (7).

Histopathologically, mucocoele are classified into four subtypes as per the World Health Organization: simple retention cysts (non-neoplastic), hyperplastic mucocoele, mucinous cystadenomas (benign neoplastic, comprising 52%), and mucinous cystadenocarcinomas (malignant, 10%) (8). Low-grade appendiceal mucinous neoplasms (LAMNs) represent an intermediate category with potential for local invasion but low metastatic risk. Accurate classification is crucial, as it dictates management and prognosis.

Surgical management is the definitive treatment, aimed at complete resection while preventing rupture. For benign or low-grade lesions confined to the appendix, simple appendectomy suffices if the base is uninvolved and margins are negative. Laparoscopic appendectomy has gained favor for its minimally invasive benefits, reduced hospital stay, and lower complication rates, provided careful

handling avoids spillage using endobags for extraction and avoiding direct grasping of the mucocoele. In suspected malignancy or base involvement, right hemicolectomy is recommended to ensure oncologic clearance, with lymph node sampling.

Appendiceal mucocoele occurs infrequently and may present with symptoms indistinguishable from acute appendicitis. Diagnosis relies on microscopic analysis. This case underscores the necessity of detailed histological review of all appendectomy specimens and provides additional documentation of non-malignant Mucinous appendiceal pathology.

Case Presentation

A 55-year-old man came to the outpatient department with a one-day history of acute onset periumbilical pain and loss of appetite. He characterised the pain as sharp and localized without radiation, and denied febrile associated symptoms, nausea, or emesis. His only medical history was hypertension diagnosed five years ago, currently managed with amlodipine 5 mg daily. He denied previous abdominal surgery, chronic illness, or drug allergy. Family history of disease was not positive for gastrointestinal conditions or cancer, such as appendicitis and colorectal neoplasia. Physical examination described an alert and oriented patient with mild discomfort. Hemodynamic parameters were within normal limits: blood pressure 130/85 mmHg, heart rate 82 beats per minute, respiratory rate 16 breaths per minute, and core temperature 36.8°C. Physical examination eliminated pallor, icterus, or adenopathy. Abdominal assessment revealed tenderness on the periumbilical region and right iliac fossa

with positive rebound sign for peritoneal inflammation. Examination revealed no palpable masses, muscular guarding, or abdominal rigidity, while intestinal sounds remained physiologic. Initial diagnostic workup included complete blood count analysis, C-reactive protein measurement, and comprehensive metabolic profile. CBC showed a white blood cell count of $12.5 \times 10^9/L$ with 80% neutrophils, indicating an inflammatory response, while haemoglobin (14.2 g/dL) and platelets ($250 \times 10^9/L$) were within normal limits. CRP was elevated at 45 mg/L. Serum electrolytes, renal, and liver function tests were unremarkable. An abdominal ultrasound was performed, revealing a thickened appendix with a hypoechoic, cystic appearance, suggestive of appendicitis. Ultrasound also noted minimal periappendiceal fluid, with no evidence of free intraperitoneal air or abscess. Initial diagnosis was acute appendicitis, prompting urgent surgical intervention. Appendectomy was performed, Gross examination revealed a specimen consisting of a markedly dilated tubular appendix measuring 4.0 x 2.5 cm, with a bulbous, cystic tip region measuring 2.5 x 2.0 x 1.5 cm located 2.5 cm from the appendicular resection margin. Serosa was smooth and glistening with focal congestion and firm fibrous adhesions to periappendiceal fat, particularly around the dilated tip. Serial sectioning showed a markedly distended lumen filled with thick, gelatinous, translucent mucoid material. The wall was thin and fibrotic without solid nodules or mass lesions. The resection margin, painted black, appeared grossly uninvolved. Microscopic description demonstrated the appendiceal wall with lumen filled with mucin. The

wall was thin and fibrotic without evidence of acute inflammation. No tuberculosis or malignancy was evident in the examined material



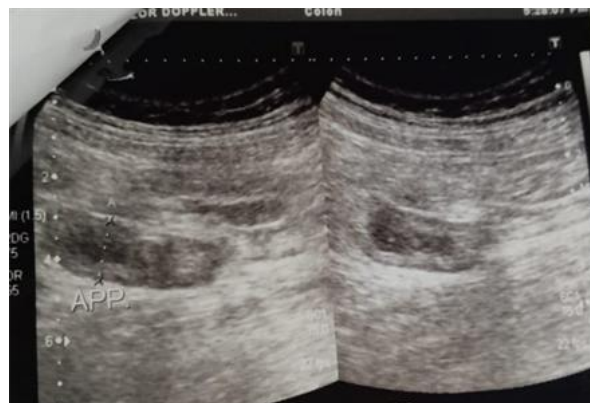

Figure 1: Ultrasound Image of the Appendix Showing a Hypoechoic Cystic Lesion with thickened appendiceal wall

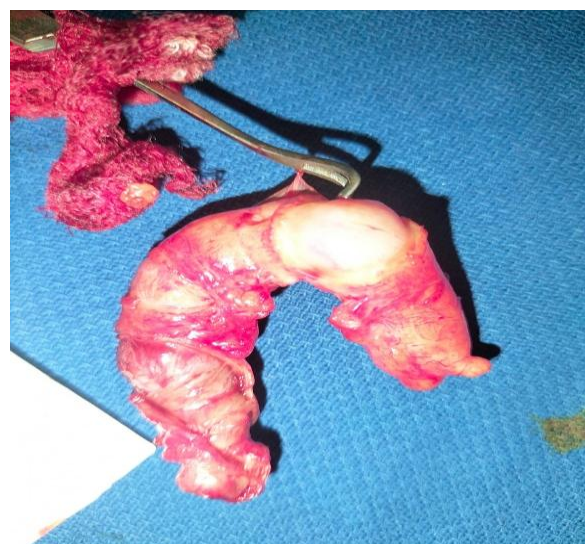

Figure 2: Gross appearance of the dilated appendiceal mucocoele showing cystic tip and mucoid content.

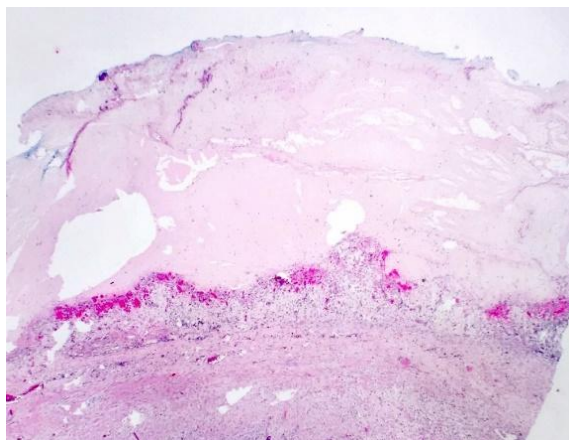

Figure 3: Microscopic view of the appendiceal wall with mucin-filled lumen and fibrotic changes.

Discussion

Appendiceal mucocoele, a condition often masquerading as acute appendicitis but histopathology confirmed benign mucin accumulation without malignancy or inflammation.(9) The gross features i.e. 4.0 x 2.5 cm dilated appendix with gelatinous mucin and fibrotic walls represent benign mucinous cystadenoma, the most common subtype, emphasizing the need for complete resection to prevent recurrence or pseudomyxoma peritonei (PMP) (10).

Surgical management in appendiceal mucocoele hinges on extent, histology, and intraoperative findings. Simple appendectomy, as performed here, is curative for confined benign lesions with negative margins (11). The choice of open appendectomy was prudent given the perforation, allowing direct visualization and minimizing spillage risk, which can precipitate PMP, mucin filled peritoneum with poor prognosis if neoplastic cells disseminate (12). Recent multicenter reviews affirm that elevated white blood cell counts, correlate with rupture risk, supporting cautious open approaches in such scenarios (13).

Laparoscopic surgery has emerged as a viable alternative for non-perforated

mucocoele, offering shorter recovery and comparable safety. However, iatrogenic perforation occurs in mishandled cases. In this case, the mid-shaft perforation precluded laparoscopy, aligning with guidelines favouring open surgery for complicated presentations to ensure oncologic integrity. Endoscopic interventions, are limited to low-pressure, non-malignant variants and require expertise to avoid incomplete treatment (14). For giant mucocoeles (>6 cm), twisted or impending rupture variants necessitate urgent intervention, often laparoscopic if feasible, to avert complications. Multidisciplinary consensus, per (Peritoneal Surface Oncology Group International) PSOGI guidelines, advocates tailored surgery: appendectomy for low-grade, hemicolectomy for high-grade or perforated neoplastic cases, and hyperthermic intraperitoneal chemotherapy (HIPEC) for PMP. In resource-limited settings, as possibly here, open surgery remains reliable, with outcomes comparable to minimally invasive methods when executed meticulously.

Conclusion: This report reinforces that while appendiceal mucocoele is rare, awareness facilitates optimal management.

Disclosure Statements

Conflict of Interest: The authors declare no conflicts of interest.

Funding: No funding was received for the preparation of this case report.

Ethical Approval: Ethical approval was obtained from Institutional Review Board with Ref: No. 59/LRH/MTI

References

1. Dhage-Ivatury S, Sugarbaker PH. Update on the surgical approach to mucocoele of the appendix. J Am Coll Surg. 2006;

- 202(4):680-4.
doi:10.1016/j.jamcollsurg.2005.12.003.
2. Fransvea P, Puccioni C, Altieri G, et al. Beyond acute appendicitis: a single-institution experience of unexpected pathology findings after 989 consecutive emergency appendectomy. *Langenbecks Arch Surg.* 2024; 409(1):87. Doi: 10.1007/s00423-024-03277-0.
3. Giambusso M, Urrico GS, Ciaccio G, Lauria F, D'Errico S. Mucocoele of the appendix: case report of a rare disease with changing diagnostic-therapeutic behavior. *J Surg Case Rep.* 2024; 2024(6):rjae397. doi:10.1093/jscr/rjae397.
4. Jones MW, Godana I, Hoilat GJ, Deppen JG. Pseudoappendicitis. In: StatPearls [Internet]. Treasure Island (FL): StatPearls Publishing; 2023 Jul 20 [updated 2025 Jan].
5. Caspi B, Cassif E, Auslender R, Herman A, Hagay Z, Appelman Z. The onion skin sign: a specific sonographic marker of appendiceal mucocoele. *J Ultrasound Med.* 2004; 23(1):117-21; quiz 122-3. doi:10.7863/jum.2004.23.1.117.
6. Kehagias I, Zygomalas A, Markopoulos G, Papandreou T, Kraniotis P. Diagnosis and treatment of mucinous appendiceal neoplasm presented as acute appendicitis. *Case Rep Oncol Med.* 2016; 2016:2161952. doi:10.1155/2016/2161952.
7. Lakemeyer L, Sander S, Wittau M, Henne-Bruns D, Kornmann M, Lemke J. Diagnostic and prognostic value of CEA and CA19-9 in colorectal cancer. *Diseases.* 2021; 9(1):21. Doi:10.3390/diseases9010021.
8. Higa E, Rosai J, Pizzimbono CA, Wise L. Mucosal hyperplasia, mucinous cystadenoma, and mucinous cystadenocarcinoma of the appendix: a re-evaluation of appendiceal "mucocoele." *Cancer.* 1973;32(6):1525-41. doi:10.1002/1097-0142(197312)32:6<1525
9. Khandwala K, Sajjad N, Khan DB, Malik AA, Memon WA, Rao MO, et al. CT features with histopathological correlation in inflammatory versus benign and malignant neoplastic appendiceal mucocoele: a retrospective cross-sectional study. *BMC Gastroenterol.* 2025; 25(1):40. Doi: 10.1186/s12876-025-03630-7.
10. Ma X, Dong W, Yang Q, Yu J, Zhou S, Zhong Y, et al. Unusual giant low-grade appendiceal mucinous neoplasm: a case report and literature review. *Medicine (Baltimore).* 2025; 104(23):e42828. doi:10.1097/MD.00000000000042828.
11. Cestino L, Festa F, Cavuoti G, Bonatti L, Soncini S, Dani L, et al. Appendiceal mucocoele: three cases with different clinical presentation and review of literature. *J Surg Case Rep.* 2020; 2020(9):rjaa344. doi:10.1093/jscr/rjaa344.
12. Singh MP. A general overview of mucocoele of appendix. *J Family Med Prim Care.* 2020; 9(12):5867-71. doi:10.4103/jfmpc.jfmpc_1547_20.
13. Khan MN, Davie E, Irshad K. The role of white cell count and C-reactive protein in the diagnosis of acute appendicitis. *J Ayub Med Coll Abbottabad.* 2004; 16(3):17-9.
14. Wang TT, He JJ, Zhou PH, Chen WW, Chen CW, Liu J. Endoscopic diagnosis and treatment of an appendiceal mucocoele: a case report. *World J Clin Cases.* 2021; 9(16):3936-42. doi:10.12998/wjcc.v9.i16.3936.

HISTORY	
Date received:	10-08-2025
Date sent for review:	24-09-2025
Date received reviewers comments:	25-09-2025
Date received revised manuscript:	26-09-2025
Date accepted:	27-09-2025

KEY FOR CONTRIBUTION OF AUTHORS:

- A. Conception/Study/Designing/Planning
- B. Active Participation in Active Methodology
- C. Interpretation/ Analysis and Discussion

CONTRIBUTION OF AUTHORS	
AUTHOR	CONTRIBUTION
Conception/Design	MY, M,F,
Data acquisition, analysis and interpretation	MD, SSUR, FA,
Manuscript writing and approval	WU, AA
All the authors agree to take responsibility for every facet of the work, making sure that any concerns about its integrity or veracity are thoroughly examined and addressed.	